

Fracture Poster Reference List

O'Graphy T, Elfeky M, Kogan J, et al. Distal phalanx fracture. Reference article, Radiopaedia.org (Accessed on 21 Sep 2025) <https://doi.org/10.53347/rID-41775>

Case courtesy of Mohammad Osama Hussein Yonso, Radiopaedia.org, rID: 91154

Case courtesy of Mohammad Osama Hussein Yonso, Radiopaedia.org. From the case rID: 91154



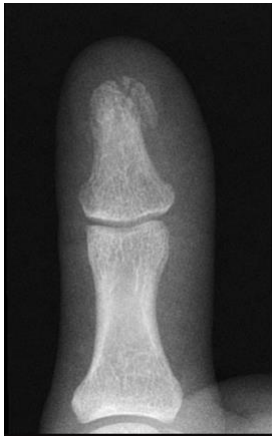

Weerakkody Y, Yap J, Ranchod A, et al. Mallet finger. Reference article, Radiopaedia.org (Accessed on 21 Sep 2025) <https://doi.org/10.53347/rID-17538>

Case courtesy of Hani M. Al Salam, Radiopaedia.org, rID: 12227

Case courtesy of Hani M. Al Salam, Radiopaedia.org. From the case rID: 12227



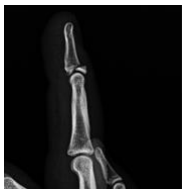

Giyab O, Volar plate avulsion fracture of the middle phalanx. Case study, Radiopaedia.org (Accessed on 23 Sep 2025) <https://doi.org/10.53347/rID-23593>

Case courtesy of Omar Giyab, Radiopaedia.org, rID: 23593

Case courtesy of Omar Giyab, Radiopaedia.org. From the case rID: 23593



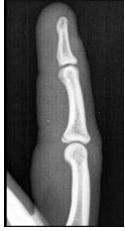

English K, Middle phalanx fracture. Case study, Radiopaedia.org (Accessed on 23 Sep 2025)
<https://doi.org/10.53347/rID-185277>

Case courtesy of Kevan English, Radiopaedia.org, rID: 185277

Case courtesy of Kevan English, [Radiopaedia.org](https://radiopaedia.org/?lang=us).
From the case [rID: 185277](https://radiopaedia.org/cases/185277?lang=us)



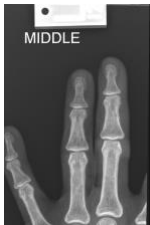

Knipe H, Fifth proximal phalanx fracture. Case study, Radiopaedia.org (Accessed on 23 Sep 2025)
<https://doi.org/10.53347/rID-48098>

Case courtesy of Henry Knipe, Radiopaedia.org, rID: 48098

Case courtesy of Henry Knipe, [Radiopaedia.org](https://radiopaedia.org/?lang=us).
From the case [rID: 48098](https://radiopaedia.org/cases/48098?lang=us)



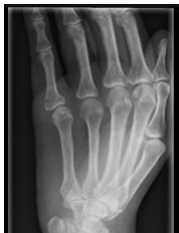

Ashraf A, Bennet fracture. Case study, Radiopaedia.org (Accessed on 23 Sep 2025)
<https://doi.org/10.53347/rID-90980>

Case courtesy of Ammar Ashraf, Radiopaedia.org, rID: 90980

Case courtesy of Ammar Ashraf, [Radiopaedia.org](https://radiopaedia.org/?lang=us).
From the case [rID: 90980](https://radiopaedia.org/cases/90980?lang=us)



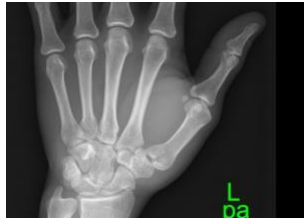

Niknejad M, Rolando fracture. Case study, Radiopaedia.org (Accessed on 23 Sep 2025)
<https://doi.org/10.53347/rID-61566>

Case courtesy of Mohammad Taghi Niknejad, Radiopaedia.org, rID: 61566

Case courtesy of Mohammad Taghi Niknejad, Radiopaedia.org. From the case rID: 61566



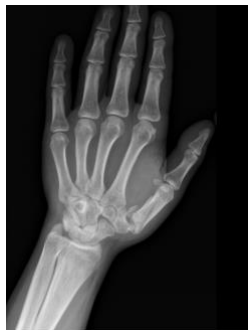

Alhusseiny K, Skier's thumb. Case study, Radiopaedia.org (Accessed on 23 Sep 2025)
<https://doi.org/10.53347/rID-166597>

Case courtesy of Khalid Alhusseiny, Radiopaedia.org, rID: 166597

Case courtesy of Khalid Alhusseiny, Radiopaedia.org. From the case rID: 166597



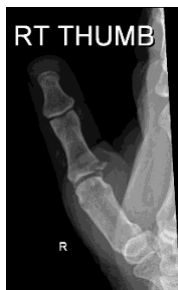

Smith D, Second metacarpal head fracture. Case study, Radiopaedia.org (Accessed on 23 Sep 2025) <https://doi.org/10.53347/rID-62100>

Case courtesy of Derek Smith, Radiopaedia.org. From the case rID: 62100

Case courtesy of Derek Smith, Radiopaedia.org, rID: 62100



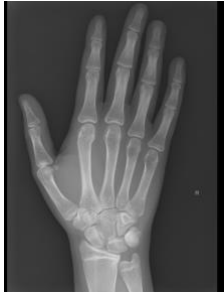

Smith D, Third metacarpal neck fracture. Case study, Radiopaedia.org (Accessed on 23 Sep 2025) <https://doi.org/10.53347/rID-35796>

Case courtesy of Derek Smith, Radiopaedia.org, rID: 35796

Case courtesy of Derek Smith, Radiopaedia.org. From the case rID: 35796



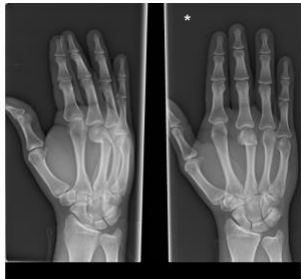

Rasuli B, Fifth metacarpal shaft fracture. Case study, Radiopaedia.org (Accessed on 24 Sep 2025) <https://doi.org/10.53347/rID-96464>

Case courtesy of Bahman Rasuli, Radiopaedia.org, rID: 96464

Case courtesy of Bahman Rasuli, Radiopaedia.org. From the case rID: 96464



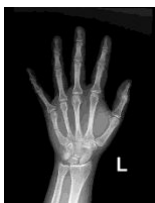

Lustosa L, 5th metacarpal base fracture. Case study, Radiopaedia.org (Accessed on 24 Sep 2025) <https://doi.org/10.53347/rID-99283>

Case courtesy of Leonardo Lustosa, Radiopaedia.org, rID: 99283

Case courtesy of Leonardo Lustosa, [Radiopaedia.org](https://radiopaedia.org/?lang=us). From the case [rID: 99283](https://radiopaedia.org/cases/99283?lang=us)



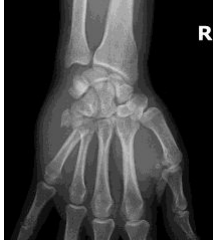

Jones J, Thumb metacarpal fracture. Case study, Radiopaedia.org (Accessed on 24 Sep 2025)
<https://doi.org/10.53347/rID-6433>

Case courtesy of Jeremy Jones, Radiopaedia.org, rID: 6433

Case courtesy of Jeremy Jones, [Radiopaedia.org](https://radiopaedia.org/?lang=us).
From the case [rID: 6433](https://radiopaedia.org/cases/6433?lang=us)



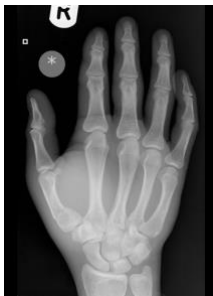

Gaillard F, Scaphoid fracture. Case study, Radiopaedia.org (Accessed on 24 Sep 2025)
<https://doi.org/10.53347/rID-18269>

Case courtesy of Frank Gaillard, Radiopaedia.org, rID: 18269

Case courtesy of Frank Gaillard, [Radiopaedia.org](https://radiopaedia.org/?lang=us).
From the case [rID: 18269](https://radiopaedia.org/cases/18269?lang=us)



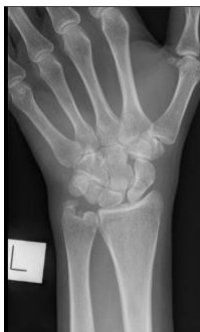

Kirby A, Scaphoid fracture. Case study, Radiopaedia.org (Accessed on 24 Sep 2025)
<https://doi.org/10.53347/rID-207610>

Case courtesy of Andrew Kirby, Radiopaedia.org, rID: 207610

Case courtesy of Andrew Kirby, Radiopaedia.org. From the case rID: 207610



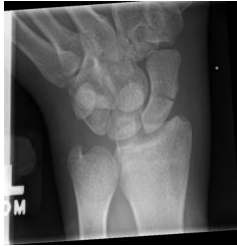

Lustosa L, Scapholunate dissociation. Case study, Radiopaedia.org (Accessed on 24 Sep 2025)
<https://doi.org/10.53347/rID-194653>

Case courtesy of Leonardo Lustosa, Radiopaedia.org, rID: 194653

Case courtesy of Leonardo Lustosa, Radiopaedia.org. From the case rID: 194653



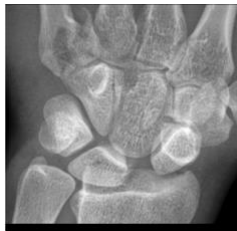

Hidayatov A, Triquetral fracture. Case study, Radiopaedia.org (Accessed on 24 Sep 2025)
<https://doi.org/10.53347/rID-52227>

Case courtesy of Ayaz Hidayatov, Radiopaedia.org, rID: 52227

Case courtesy of Ayaz Hidayatov, Radiopaedia.org. From the case rID: 52227



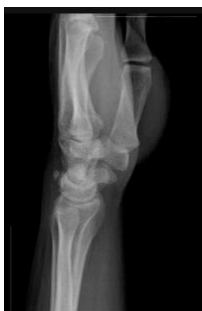

Alkhaderi S, Perilunate dislocation. Case study, Radiopaedia.org (Accessed on 24 Sep 2025)
<https://doi.org/10.53347/rID-41561>

Case courtesy of Sakher Alkhaderi, Radiopaedia.org, rID: 41561

Case courtesy of Sakher Alkhaderi, [Radiopaedia.org](https://radiopaedia.org/?lang=us). From the case [rID: 41561](https://radiopaedia.org/cases/41561?lang=us)



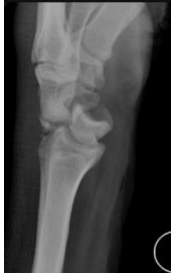

Mshvildadze T, Lunate dislocation. Case study, Radiopaedia.org (Accessed on 24 Sep 2025)
<https://doi.org/10.53347/rID-205841>

Case courtesy of Tornike Mshvildadze, Radiopaedia.org, rID: 205841

Case courtesy of Tornike Mshvildadze, [Radiopaedia.org](https://radiopaedia.org/?lang=us). From the case [rID: 205841](https://radiopaedia.org/cases/205841?lang=us)



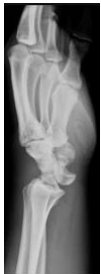

Jones J, Distal radial buckle fracture. Case study, Radiopaedia.org (Accessed on 24 Sep 2025)
<https://doi.org/10.53347/rID-76698>

Case courtesy of Jeremy Jones, Radiopaedia.org, rID: 76698

Case courtesy of Jeremy Jones, [Radiopaedia.org](https://radiopaedia.org/?lang=us). From the case [rID: 76698](https://radiopaedia.org/cases/76698?lang=us)



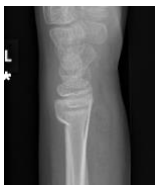

Benoudina S, Distal third radius fracture. Case study, Radiopaedia.org (Accessed on 24 Sep 2025)
<https://doi.org/10.53347/rID-23864>

Case courtesy of Samir Benoudina, Radiopaedia.org, rID: 23864

Case courtesy of Samir Benoudina, Radiopaedia.org. From the case rID: 23864



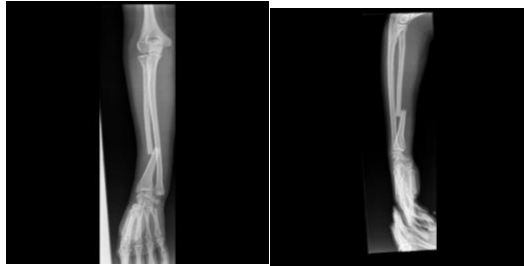

Elfeky M, Proximal ulna fracture. Case study, Radiopaedia.org (Accessed on 24 Sep 2025)
<https://doi.org/10.53347/rID-171286>

Case courtesy of Mostafa Elfeky, Radiopaedia.org, rID: 171286

Case courtesy of Mostafa Elfeky, Radiopaedia.org. From the case rID: 171286



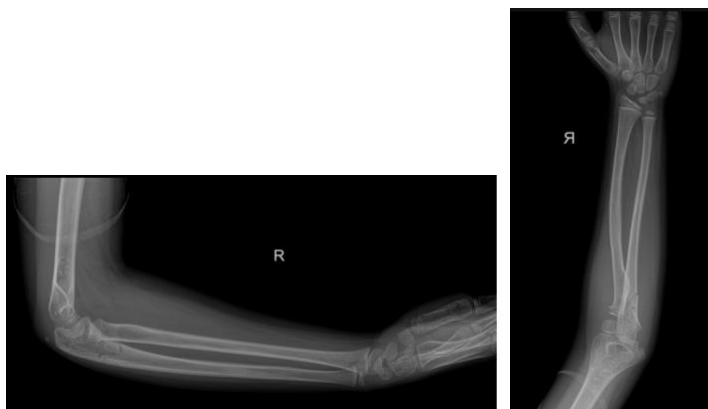

Lay S, Galeazzi fracture. Case study, Radiopaedia.org (Accessed on 24 Sep 2025)
<https://doi.org/10.53347/rID-51474>

Case courtesy of Sovann Vathana Lay, Radiopaedia.org, rID: 51474

Case courtesy of Sovann Vathana Lay, Radiopaedia.org. From the case rID: 51474



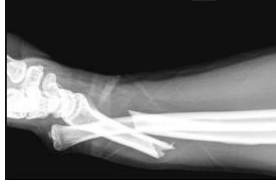

Lustosa L, Supracondylar fracture - Gartland type I. Case study, Radiopaedia.org (Accessed on 26 Sep 2025) <https://doi.org/10.53347/rID-97116>

Case courtesy of Leonardo Lustosa, Radiopaedia.org, rID: 97116

Case courtesy of Leonardo Lustosa, Radiopaedia.org. From the case rID: 97116



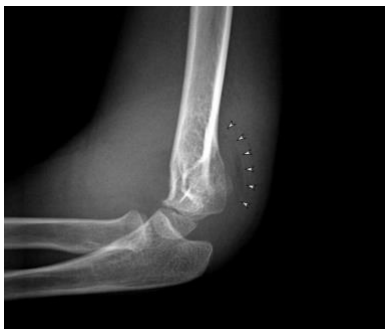

Lustosa L, Supracondylar fracture - Gartland type I. Case study, Radiopaedia.org (Accessed on 26 Sep 2025) <https://doi.org/10.53347/rID-97116>

Case courtesy of Leonardo Lustosa, Radiopaedia.org, rID: 97116

Case courtesy of Leonardo Lustosa, Radiopaedia.org. From the case rID: 97116



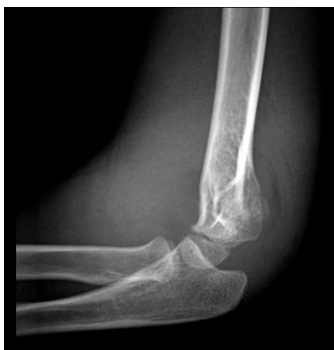

Lustosa L, Supracondylar fracture - Gartland type II. Case study, Radiopaedia.org (Accessed on 26 Sep 2025) <https://doi.org/10.53347/rID-99447>

Case courtesy of Leonardo Lustosa, Radiopaedia.org, rID: 99447

Case courtesy of Leonardo Lustosa, Radiopaedia.org. From the case rID: 99447



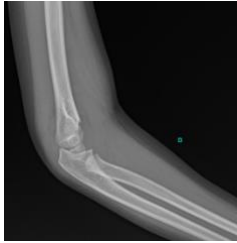

Lustosa L, Supracondylar fracture - Gartland type II. Case study, Radiopaedia.org (Accessed on 26 Sep 2025) <https://doi.org/10.53347/rID-151142>

Case courtesy of Leonardo Lustosa, Radiopaedia.org, rID: 151142

Case courtesy of Leonardo Lustosa, Radiopaedia.org. From the case rID: 151142



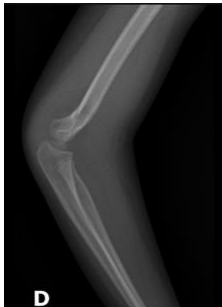

Mahmud A, Supracondylar fracture - type IIIa. Case study, Radiopaedia.org (Accessed on 26 Sep 2025) <https://doi.org/10.53347/rID-79074>

Case courtesy of Amir Mahmud, Radiopaedia.org, rID: 79074

Case courtesy of Amir Mahmud, Radiopaedia.org. From the case rID: 79074



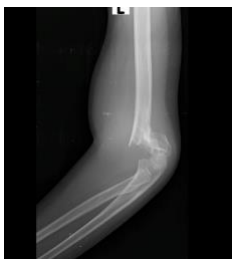

Gaillard F, Lateral condyle fracture. Case study, Radiopaedia.org (Accessed on 26 Sep 2025)
<https://doi.org/10.53347/rID-10274>

Case courtesy of Frank Gaillard, Radiopaedia.org, rID: 10274

Case courtesy of Frank Gaillard, [Radiopaedia.org](https://radiopaedia.org/?lang=us).
From the case [rID: 10274](https://radiopaedia.org/cases/10274?lang=us)



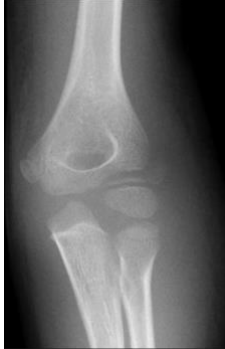

Lustosa L, Olecranon fracture. Case study, Radiopaedia.org (Accessed on 26 Sep 2025)
<https://doi.org/10.53347/rID-146608>

Case courtesy of Leonardo Lustosa, Radiopaedia.org, rID: 146608

Case courtesy of Leonardo Lustosa, [Radiopaedia.org](https://radiopaedia.org/?lang=us).
From the case [rID: 146608](https://radiopaedia.org/cases/146608?lang=us)



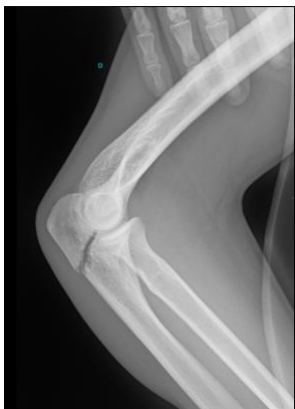

Wells J, Radial head fracture. Case study, Radiopaedia.org (Accessed on 26 Sep 2025)
<https://doi.org/10.53347/rID-187091>

Case courtesy of Joshua Wells, Radiopaedia.org, rID: 187091

Case courtesy of Joshua Wells, [Radiopaedia.org](https://radiopaedia.org/?lang=us).
From the case [rID: 187091](https://radiopaedia.org/cases/187091?lang=us)



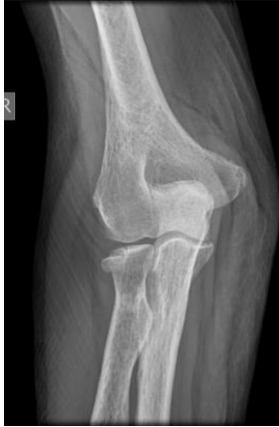

Knipe H, Radial neck fracture. Case study, Radiopaedia.org (Accessed on 26 Sep 2025)
<https://doi.org/10.53347/rID-47885>

Case courtesy of Henry Knipe, Radiopaedia.org, rID: 47885

Case courtesy of Henry Knipe, [Radiopaedia.org](https://radiopaedia.org/?lang=us).
From the case [rID: 47885](https://radiopaedia.org/cases/47885?lang=us)



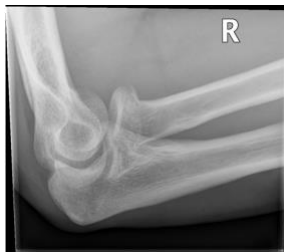

Gaillard F, Posterior elbow dislocation. Case study, Radiopaedia.org (Accessed on 26 Sep 2025)
<https://doi.org/10.53347/rID-13526>

Case courtesy of Frank Gaillard, Radiopaedia.org, rID: 13526

Case courtesy of Frank Gaillard, [Radiopaedia.org](https://radiopaedia.org/?lang=us).
From the case [rID: 13526](https://radiopaedia.org/cases/13526?lang=us)



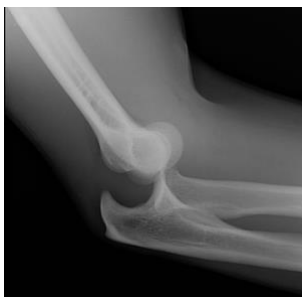

Jones J, Nondisplaced ulna fracture. Case study, Radiopaedia.org (Accessed on 26 Sep 2025)
<https://doi.org/10.53347/rID-218526>

Case courtesy of Jeremy Jones, Radiopaedia.org, rID: 218526

Case courtesy of Jeremy Jones, [Radiopaedia.org](https://radiopaedia.org/?lang=us).
From the case [rID: 218526](https://radiopaedia.org/cases/218526?lang=us)



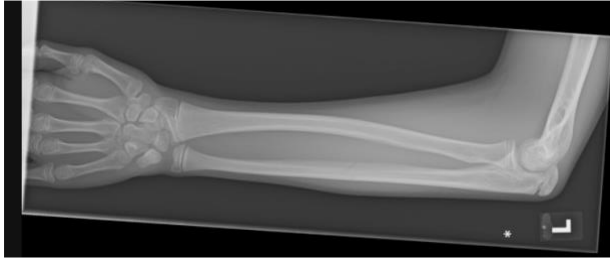

Baker A, Midshaft radius and ulnar fractures. Case study, Radiopaedia.org (Accessed on 26 Sep 2025) <https://doi.org/10.53347/rID-69952>

Case courtesy of Andrew Baker, Radiopaedia.org, rID: 69952

Case courtesy of Andrew Baker, [Radiopaedia.org](https://radiopaedia.org/?lang=us).
From the case [rID: 69952](https://radiopaedia.org/cases/69952?lang=us)



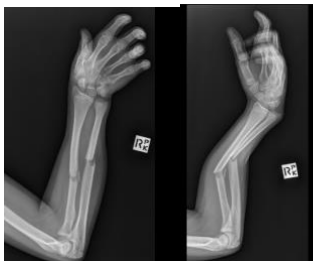

Murphy A, Monteggia fracture. Case study, Radiopaedia.org (Accessed on 26 Sep 2025)
<https://doi.org/10.53347/rID-47727>

Case courtesy of Andrew Murphy, Radiopaedia.org, rID: 47727

Case courtesy of Andrew Murphy, [Radiopaedia.org](https://radiopaedia.org/?lang=us). From the case [rID: 47727](https://radiopaedia.org/?lang=us)

<https://radiopaedia.org/cases/47727?lang=us>>rID: 47727



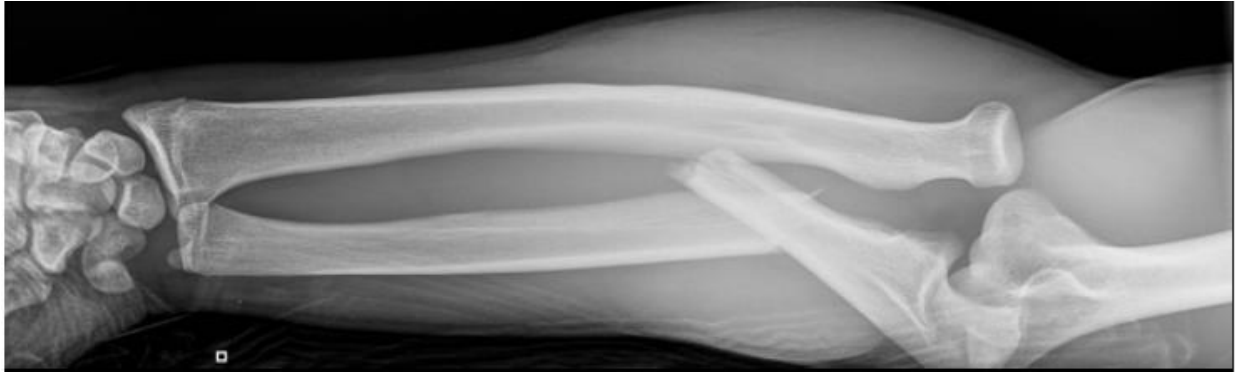

Hacking C, DRUJ dislocation. Case study, Radiopaedia.org (Accessed on 26 Sep 2025)

<https://doi.org/10.53347/rID-58549>

Case courtesy of Craig Hacking, Radiopaedia.org, rID: 58549

Case courtesy of Craig Hacking, Radiopaedia.org.

From the case rID: 58549



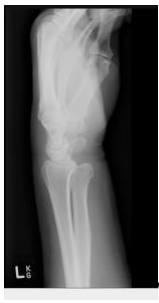

Jones J, Anterior shoulder dislocation. Case study, Radiopaedia.org (Accessed on 26 Sep 2025)

<https://doi.org/10.53347/rID-7132>

Case courtesy of Jeremy Jones, Radiopaedia.org, rID: 7132

Case courtesy of Jeremy Jones, Radiopaedia.org.

From the case rID: 7132



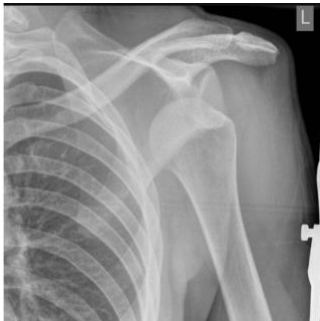

Murphy A, Posterior shoulder dislocation. Case study, Radiopaedia.org (Accessed on 26 Sep 2025)
<https://doi.org/10.53347/rID-46646>

Case courtesy of Andrew Murphy, Radiopaedia.org, rID: 46646

Case courtesy of Andrew Murphy, Radiopaedia.org. From the case rID: 46646



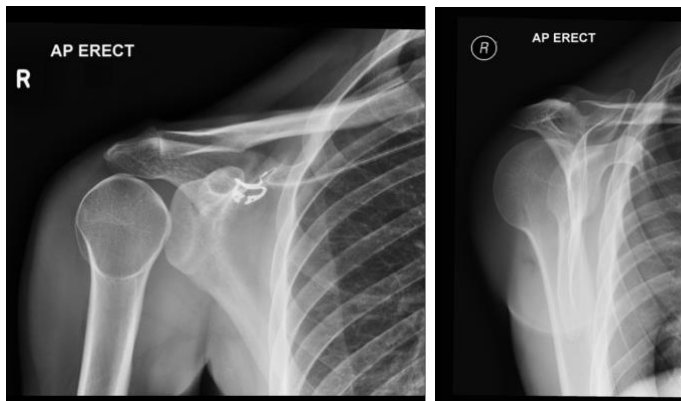

Patel M, Proximal humerus fracture. Case study, Radiopaedia.org (Accessed on 06 Oct 2025)
<https://doi.org/10.53347/rID-85853>

Case courtesy of Maulik S Patel, Radiopaedia.org, rID: 85853

Case courtesy of Maulik S Patel, Radiopaedia.org. From the case rID: 85853



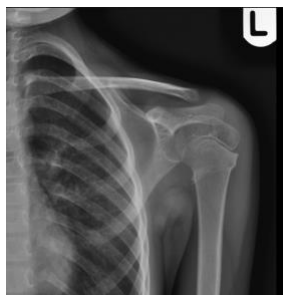

Benoudina S, Humeral shaft fracture. Case study, Radiopaedia.org (Accessed on 06 Oct 2025)
<https://doi.org/10.53347/rID-48899>

Case courtesy of Samir Benoudina, Radiopaedia.org, rID: 48899

Case courtesy of Samir Benoudina, Radiopaedia.org. From the case rID: 48899



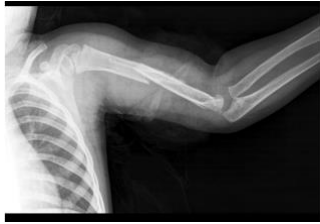

Pascoe H, Clavicle fracture. Case study, Radiopaedia.org (Accessed on 06 Oct 2025)
<https://doi.org/10.53347/rID-62007>

Case courtesy of Heather Pascoe, Radiopaedia.org, rID: 62007

Case courtesy of Heather Pascoe, Radiopaedia.org. From the case rID: 62007



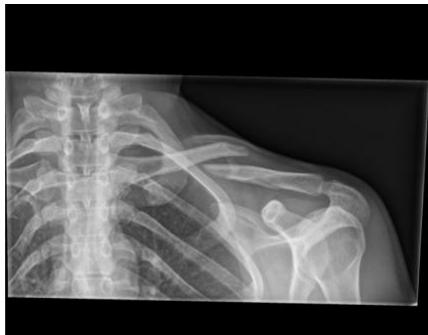

Yonso M, Scapula comminuted fracture. Case study, Radiopaedia.org (Accessed on 06 Oct 2025)
<https://doi.org/10.53347/rID-175125>

Case courtesy of Mohammad Osama Hussein Yonso, Radiopaedia.org, rID: 175125

Case courtesy of Mohammad Osama Hussein Yonso, Radiopaedia.org. From the case rID: 175125



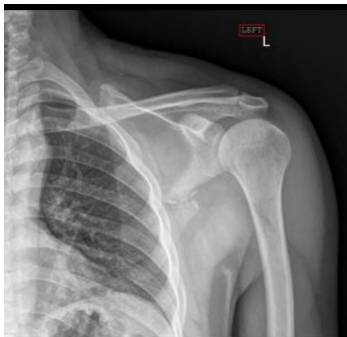

Yonso M, Patella fracture. Case study, Radiopaedia.org (Accessed on 07 Oct 2025)
<https://doi.org/10.53347/rID-84299>

Case courtesy of Mohammad Osama Hussein Yonso, Radiopaedia.org, rID: 84299

Case courtesy of Mohammad Osama Hussein Yonso, Radiopaedia.org. From the case rID: 84299



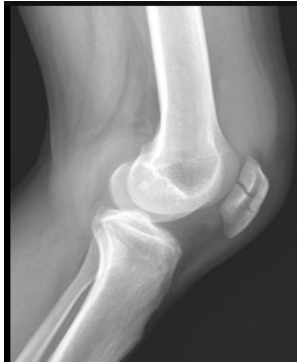

Alhusseiny K, Tibial plateau fracture. Case study, Radiopaedia.org (Accessed on 07 Oct 2025)
<https://doi.org/10.53347/rID-170144>

Case courtesy of Khalid Alhusseiny, Radiopaedia.org, rID: 170144

Case courtesy of Khalid Alhusseiny, Radiopaedia.org. From the case rID: 170144



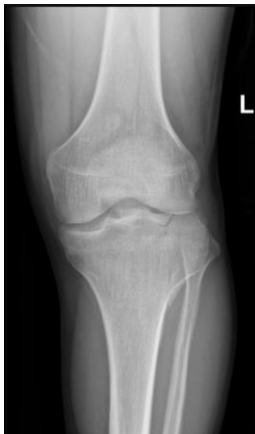

Danesh M, Tibial shaft fracture. Case study, Radiopaedia.org (Accessed on 07 Oct 2025)
<https://doi.org/10.53347/rID-99304>

Case courtesy of Muhammad Ali Danesh, Radiopaedia.org, rID: 99304

Case courtesy of Muhammad Ali Danesh, Radiopaedia.org. From the case rID: 99304



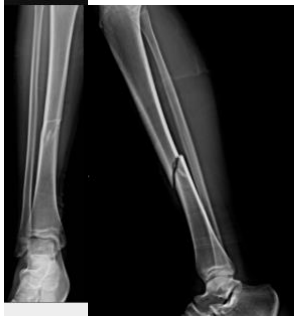

Jones J, Toddler's fracture visible on one view. Case study, Radiopaedia.org (Accessed on 07 Oct 2025) <https://doi.org/10.53347/rID-22111>

Case courtesy of Jeremy Jones, Radiopaedia.org, rID: 22111

Case courtesy of Jeremy Jones, Radiopaedia.org. From the case rID: 22111



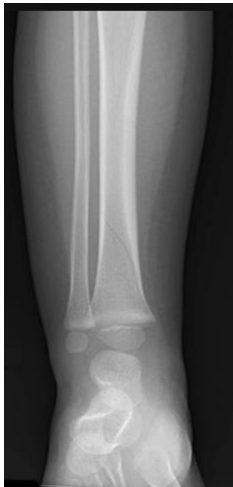

Hapugoda S, Proximal fibular fracture. Case study, Radiopaedia.org (Accessed on 07 Oct 2025) <https://doi.org/10.53347/rID-53886>

Case courtesy of Sachi Hapugoda, Radiopaedia.org, rID: 53886

Case courtesy of Sachi Hapugoda, Radiopaedia.org. From the case rID: 53886



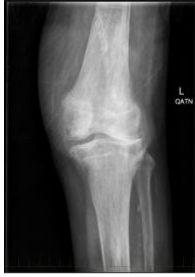

Gaillard F, Ankle fracture - Weber A. Case study, Radiopaedia.org (Accessed on 13 Oct 2025)
<https://doi.org/10.53347/rID-7965>

Case courtesy of Frank Gaillard, Radiopaedia.org, rID: 7965

Case courtesy of Frank Gaillard, [Radiopaedia.org](https://radiopaedia.org/?lang=us).
From the case [rID: 7965](https://radiopaedia.org/cases/7965?lang=us)



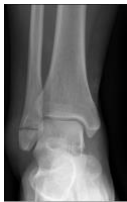

Er A, Isolated medial malleolar fracture. Case study, Radiopaedia.org (Accessed on 13 Oct 2025)
<https://doi.org/10.53347/rID-95839>

Case courtesy of Amanda Er, Radiopaedia.org, rID: 95839

Case courtesy of Amanda Er, [Radiopaedia.org](https://radiopaedia.org/?lang=us).
From the case [rID: 95839](https://radiopaedia.org/cases/95839?lang=us)



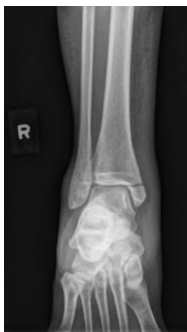

Yonso M, Calcaneus fracture. Case study, Radiopaedia.org (Accessed on 14 Oct 2025)
<https://doi.org/10.53347/rID-92892>

Case courtesy of Mohammad Osama Hussein Yonso, Radiopaedia.org, rID: 92892

Case courtesy of Mohammad Osama Hussein Yonso, Radiopaedia.org. From the case rID: 92892



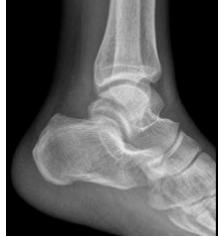

Patel M, Fracture of talus. Case study, Radiopaedia.org (Accessed on 14 Oct 2025)
<https://doi.org/10.53347/rID-18017>

Case courtesy of Maulik S Patel, Radiopaedia.org, rID: 18017

Case courtesy of Maulik S Patel, Radiopaedia.org. From the case rID: 18017



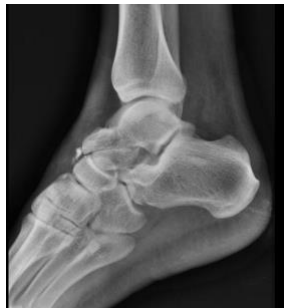

Knipe H, Navicular fracture. Case study, Radiopaedia.org (Accessed on 14 Oct 2025)
<https://doi.org/10.53347/rID-31710>

Case courtesy of Henry Knipe, Radiopaedia.org, rID: 31710

Case courtesy of Henry Knipe, Radiopaedia.org. From the case rID: 31710



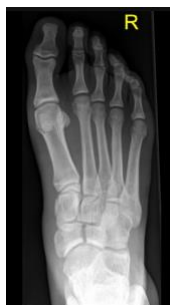

Yonso M, Bimalleolar ankle fracture. Case study, Radiopaedia.org (Accessed on 14 Oct 2025)
<https://doi.org/10.53347/rID-175203>

Case courtesy of Mohammad Osama Hussein Yonso, Radiopaedia.org, rID: 175203

Case courtesy of Mohammad Osama Hussein Yonso, Radiopaedia.org. From the case rID: 175203



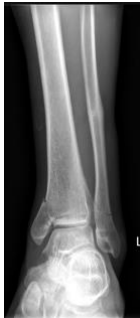

Tost N, Trimalleolar fracture. Case study, Radiopaedia.org (Accessed on 14 Oct 2025)
<https://doi.org/10.53347/rID-209414>

Case courtesy of Nicholas Tost, Radiopaedia.org, rID: 209414

Case courtesy of Nicholas Tost, Radiopaedia.org. From the case rID: 209414



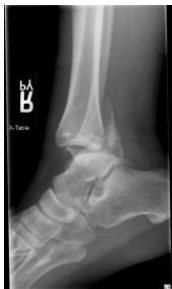

Yonso M, Metatarsal fracture. Case study, Radiopaedia.org (Accessed on 14 Oct 2025)
<https://doi.org/10.53347/rID-92592>

Case courtesy of Mohammad Osama Hussein Yonso, Radiopaedia.org, rID: 92592

Case courtesy of Mohammad Osama Hussein Yonso, Radiopaedia.org. From the case rID: 92592



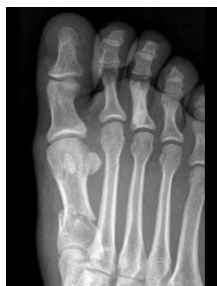

Yonso M, Metatarsal fracture. Case study, Radiopaedia.org (Accessed on 14 Oct 2025)
<https://doi.org/10.53347/rID-183404>

Case courtesy of Mohammad Osama Hussein Yonso, Radiopaedia.org, rID: 183404

Case courtesy of Mohammad Osama Hussein Yonso, Radiopaedia.org. From the case rID: 183404



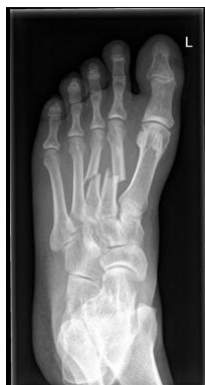

Yonso M, Metatarsal fracture. Case study, Radiopaedia.org (Accessed on 14 Oct 2025)
<https://doi.org/10.53347/rID-88091>

Case courtesy of Mohammad Osama Hussein Yonso, Radiopaedia.org, rID: 88091

Case courtesy of Mohammad Osama Hussein Yonso, Radiopaedia.org. From the case rID: 88091



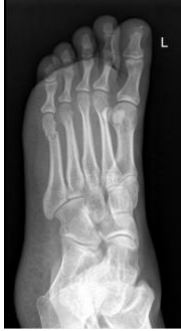

Jones J, Base of 5th metatarsal apophysis and fracture. Case study, Radiopaedia.org (Accessed on 14 Oct 2025) <https://doi.org/10.53347/rID-30847>

Case courtesy of Jeremy Jones, Radiopaedia.org, rID: 30847

Case courtesy of Jeremy Jones, [Radiopaedia.org](https://radiopaedia.org/?lang=us). From the case [rID: 30847](https://radiopaedia.org/cases/30847?lang=us)



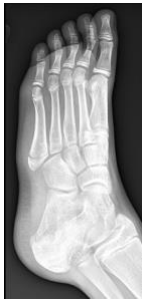

Yonso M, Fifth metatarsal base fracture - Jones fracture. Case study, Radiopaedia.org (Accessed on 14 Oct 2025) <https://doi.org/10.53347/rID-86618>

Case courtesy of Mohammad Osama Hussein Yonso, Radiopaedia.org, rID: 86618

Case courtesy of Mohammad Osama Hussein Yonso, [Radiopaedia.org](https://radiopaedia.org/?lang=us). From the case [rID: 86618](https://radiopaedia.org/cases/86618?lang=us)



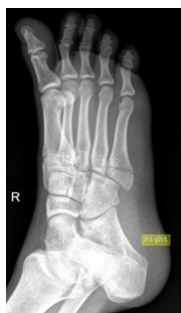

Yonso M, Stress fracture. Case study, Radiopaedia.org (Accessed on 14 Oct 2025) <https://doi.org/10.53347/rID-93485>

Case courtesy of Mohammad Osama Hussein Yonso, Radiopaedia.org, rID: 93485

Case courtesy of Mohammad Osama Hussein Yonso, Radiopaedia.org. From the case rID: 93485



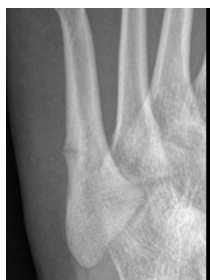

Matozinho H, Lisfranc fracture, Myerson type A. Case study, Radiopaedia.org (Accessed on 14 Oct 2025) <https://doi.org/10.53347/rID-81666>

Case courtesy of Hemilianna Hadassa Silva Matozinho, Radiopaedia.org, rID: 81666

Case courtesy of Hemilianna Hadassa Silva Matozinho, Radiopaedia.org. From the case rID: 81666



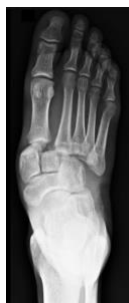

Chan A, Fifth proximal phalanx fracture of the foot. Case study, Radiopaedia.org (Accessed on 14 Oct 2025) <https://doi.org/10.53347/rID-178088>

Case courtesy of Anson Chan, Radiopaedia.org, rID: 178088

Case courtesy of Anson Chan, [Radiopaedia.org](https://radiopaedia.org/?lang=us). From the case [rID: 178088](https://radiopaedia.org/cases/178088?lang=us)



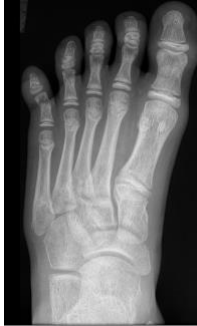

Rasuli B, Great toe distal phalanx fracture. Case study, Radiopaedia.org (Accessed on 14 Oct 2025) <https://doi.org/10.53347/rID-83589>

Case courtesy of Bahman Rasuli, Radiopaedia.org, rID: 83589

Case courtesy of Bahman Rasuli, [Radiopaedia.org](https://radiopaedia.org/?lang=us). From the case [rID: 83589](https://radiopaedia.org/cases/83589?lang=us)

